

spaces with occasional thrombi. The walls of the vascular spaces were formed by fibrous tissue with small amounts of smooth muscle without obvious elastic lamina resembling venous walls. The observed synovial siderosis was an apparent consequence of the vascular lesion.

Discussion

Klippel–Trenaunay syndrome has 3 essential features: cutaneous hemangiomas, varicose veins and hypertrophy of the involved limbs in length or girth, or both.¹ Both bones and soft tissue are usually affected by the hypertrophy. The arteriovenous malformation effects are polysystemic.

Patients with this syndrome are at risk of thromboembolic disease. Baskerville's report² shows that 7 (14%) of 49 patients with Klippel–Trenaunay syndrome had pulmonary emboli and 8 (16%) of 49 had DVT. Muluk and colleagues³ also suggested that patients with Klippel–Trenaunay syndrome are at risk for pulmonary emboli and DVT. Our patient was given anticoagulation prophylactically and has no evidence of DVT.

Surgery for patients with Klippel–

Trenaunay syndrome has been recommended only for disabling problems when the benefit is fairly predictable.

Our patient clearly had a severe degenerative arthritis secondary to the underlying arteriovenous malformations. The radiographic findings of an enlarged and squared patella and femoral condyles, and generalized osteoporosis are similar to the radiographic findings of hemophiliac arthropathy.⁴ The grey-black synovium found in our patient is also similar to the synovial siderosis found in hemophilia. In both hemophilia and Klippel–Trenaunay syndrome, chronic recurrent intra-articular bleeding is thought to result in these changes. The siderosis and arteriovenous malformations found within the synovium of our patient support this theory.

There are no known previous reports of total knee arthroplasty in patients with Klippel–Trenaunay syndrome. Since the radiographic and histologic findings of knee arthropathy in this case of Klippel–Trenaunay syndrome bears a great similarity to hemophiliac arthropathy, it is reasonable to assume that the long-term results of total knee arthroplasty in this syndrome will be similar to those in hemophilia. Most hemophiliacs with to-

tal knee arthroplasty have a good to excellent long-term result.⁵ Long-term follow-up of our patient will reveal if this assumption is correct.

Competing interests: None declared.

References

1. Morrisey RT, Weinstein SL, editors. *Lovell and Winter's paediatric orthopaedics*. New York: Lippincott-Raven; 1996. p. 305-7.
2. Baskerville PA. Thromboembolic disease and congenital venous abnormalities. *Phlebologie* 1987;40:531-6.
3. Muluk SC, Ginns LC, Semigram MJ, Kaufman JA, Gertler JP. Klippel–Trenaunay syndrome with multiple pulmonary emboli — an unusual cause of progressive pulmonary dysfunction. *J Vasc Surg* 1995;21:686-90.
4. Miller MD. *Review of orthopaedics*. 2nd ed. Toronto: WB Saunders; 1996.
5. Karthaus RP, Novakova IR. Total knee replacement in haemophiliac arthroplasty. *J Bone Joint Surg Br* 1988;70:382-5.

Soft-tissue textiloma: a potential diagnostic pitfall

Elyazid Mouhsine, MD;* Nermin Halkic, MD;† Raffaele Garofalo, MD,* Sophia Taylor, MD;‡
Nicolas Theumann, MD;§ Louis Guillou, MD;‡ Pierre François Leyvraz, MD*

The reported frequency of accidentally forgotten foreign bodies in surgery varies between 1 in 1000 and 1 in 10 000 interventions.¹ The real incidence of retained gauze is hard to determine because of difficulty in obtaining an accurate figure for the occurrence of new cases. Moreover, most patients with retained intra-abdominal gauze may re-

main asymptomatic, and its presence may be discovered incidentally after many years.² We report such a case of a textiloma that was found many years after the initial causative procedure.

Case report

A 58-year-old man had a 1.5-year history

of swelling and tethering in the lower third of his left leg. His medical history included a right inguinal hernia repaired 15 years previously, stripping of varicose veins of his left leg 8 years after that and gout and hypercholesterolemia. On admission to our orthopedic centre his general condition was good, he had a normal gait without a limp and there was slight

From the Departments of *Orthopaedic Surgery and Traumatology, †General Surgery, ‡Pathology and §Radiology, University Hospital, Lausanne, Switzerland.

Accepted for publication Mar. 9, 2005.

Correspondence to: Dr. Elyazid Mouhsine, Department of Orthopaedic Surgery and Traumatology, University Hospital (CHUV), OIR-BH 14, Rue du Bugnon 46, CH 1011 Lausanne, Switzerland; fax +41 21 314 29 74; elyazid.mouhsine@hosr.hospvd.ch

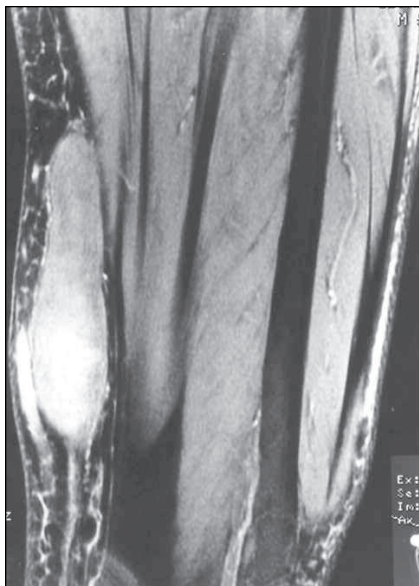

FIG. 1. MRI of the lower left leg shows a spindled-shaped mass, 2 cm wide, 6 cm long and 15 cm thick, surrounded by fatty subcutaneous tissue.

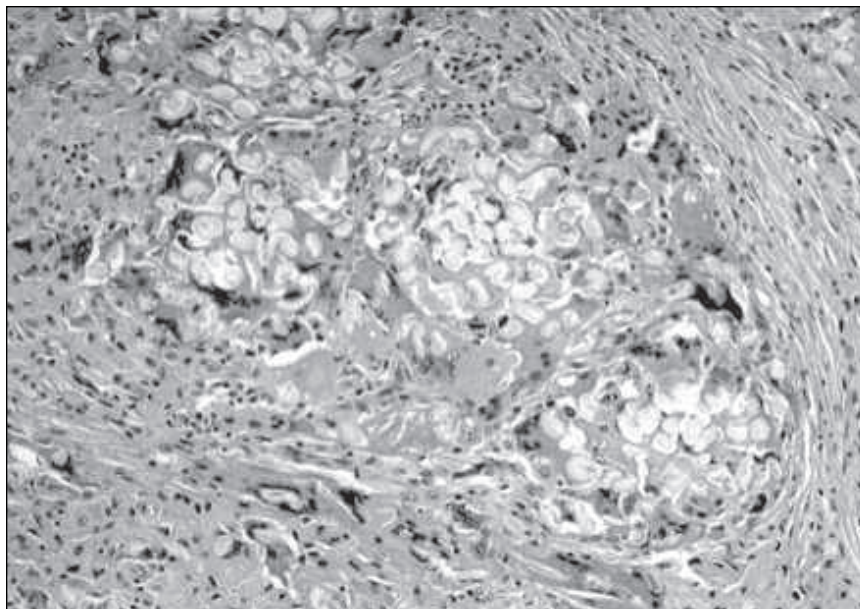

FIG. 2. Histologic section showing a large foreign-body granuloma.

edema of his left ankle and distal third of the ipsilateral calf with the presence of orcein dermatitis. A 6 × 4-cm hard, indolent mass was palpable in the anterointernal side of the distal third of the leg. This mass was adherent to subcutaneous tissues, though unattached to deep tissue. A small surgical scar (5 mm) from the varicose vein operation, appeared centred on the mass. Results of the rest of the physical examination and laboratory investigation were normal. A plain x-ray film of the left lower extremity and ankle joint highlighting soft tissue showed a noncalcified tumefaction of the soft tissue with normal bone structure.

Ultrasonography revealed the presence of a soft-tissue solid, high echogenic mass, 2 cm wide and 10 cm thick. This mass appeared to be surrounded by multiple blood vessels. MRI (Fig. 1) confirmed the presence of a spindled-shaped mass measuring 2 × 6 × 15 cm, well surrounded in depth by fatty subcutaneous tissue. There was a hyposignal on T_1 -weighted and hypersignal on T_2 -weighted images with respect to the surrounding fatty tissue, with a small white nucleus, which seemed to have central necrosis. The mass appeared to be fibrous in nature. After intravenous injection of gadolinium, the mass enhanced and showed a strong vascularization with large draining veins. The provi-

sional diagnosis was a tumour of mesenchymal origin.

At operation, an old surgical gauze was found. Histologic examination revealed a large foreign-body granuloma (Fig. 2). There was no sign of malignancy.

Discussion

The clinical presentation of textiloma may be acute or relatively delayed. The exudative form usually presents with earlier clinical manifestations because of the possibility of secondary superinfection resulting in sepsis or because of the formation of a fistula. The delayed forms are tumoral and generally appear after about 2 years but may remain latent for many years. Textiloma represents a complication of all forms of surgery: abdominal (52%), gynecologic (22%), urologic and vascular (10%), and orthopedic and spinal (6%).

The best approach to textiloma is prevention, which avoids reoperation. The principal preventive measure is to count the pieces of surgical gauze. A discrepancy in the gauze count was documented in 30 (76%) in a recent series of 40 cases of textiloma, only 2 of which were in a musculoskeletal area.³

It is interesting that emergency opera-

tions are implicated in only 30% of cases of textiloma, whereas 70% appear after elective operations.⁴ Although no fatal complications in a musculoskeletal site have been reported, the diagnosis is difficult and costly.

Depending on the clinical presentation, a differential diagnosis of focal myositis or infection should be considered in cases of possible tumoral or pseudotumoral lesions.

Competing interests: None declared.

References

1. Grieten M, Van Poppel H, Baert L, Baert AL, Oyen R. Renal pseudotumor due to a retained perirenal sponge: CT features. *J Comput Assist Tomogr* 1992;16:305-7.
2. Cowin DJ, Powell GJ, Spanier SS, Makley JT, Scarborough MT. Thigh mass in a 73-year-old man. *Clin Orthop* 1999;366:282-5,288-90.
3. Salzano A, De Rosa A, Borruso G, Giordano G, Gatta G. A case of gossypiboma of the knee. Its computed tomographic diagnosis. *Radiol Med (Torino)* 2000;99:188-9.
4. Le Neel JC, De Cussac JB, Dupas B, Letessier E, Borde L, Eloufir M, et al. [Textilomes. A propos de 25 cas et revue de littérature.] *Chirurgie* 1994-95;120:272-7.