

Radiology for the Surgeon

Chirurgie et radiologie

CASE 7. PRESENTATION

A patient presents with acute pain in the left lower quadrant, a mild fever and mild leukocytosis, suggestive of diverticulitis. From the computed tomography scan, can you make the diagnosis? For the answer, please see page 35.



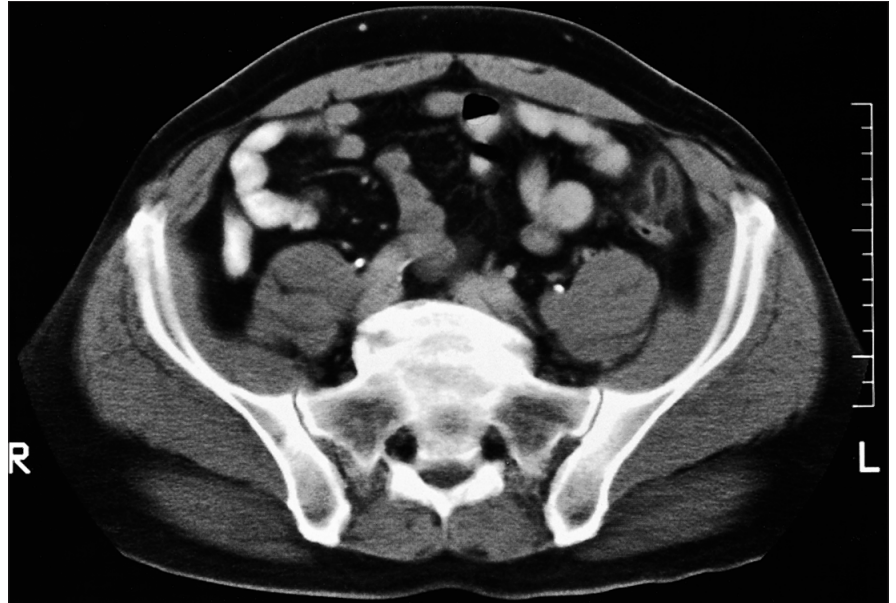

Submitted by Marc Garant, MD, Department of Radiology, The Montreal General Hospital, and Lawrence A. Stein, MD, FRCPC, Department of Radiology, Royal Victoria Hospital, Montreal, Que.

Submissions to "Radiology for the Surgeon" should be sent to Dr. Lawrence A. Stein, c/o Dr. Jonathan L. Meakins, Rm. S10.34, Royal Victoria Hospital, 687 Pine Ave. W, Montreal, QC H3A 1A1

NOTICE OF CHANGE OF ADDRESS AVIS DE CHANGEMENT D'ADRESSE

To ensure that you continue to receive the *Canadian Journal of Surgery* without interruption, please fill in and mail this form before you move.

Avant de déménager, assurez-vous de recevoir sans interruption le *Journal canadien de chirurgie* en complétant et en expédiant le formulaire suivant.

Please print / En lettres moulées, svp

Name / Nom.

Old address / Ancienne adresse

New address / Nouvelle adresse

Date effective / Date de prise d'effet

Subscribers please mail to: Information Technology, Canadian Medical Association, PO Box 8650, Ottawa ON K1G 0G8.

Abonnés, veuillez expédier à : Technologies de l'information, Association médicale canadienne, CP 8650, Ottawa ON K1G 0G8.

US address changes / Les Postes américaines enverront les changements d'adresse à : INSA, PO Box 1518, Champlain NY 12919-1518