Brief Communication Communication abrégrée

INTRAOSSEOUS PARAGANGLIOMA OF THE SACRUM: A CASE REPORT

Chad P. Coles, MD;* David I. Alexander, MD;* Michael Gross, MD;* Renn O. Holness, MD;† Alan A. Covert, MD;‡ Shawn K. Murray, MD;

he paraganglion system, a component of the neuroendocrine system, comprises the adrenal medullae and the extra-adrenal paraganglion system. Tissues of the extra-adrenal system have been classified into 4 groups: branchiomeric (associated with arterial vessels and cranial nerves derived from the branchial arches); intravagal; aorticosympathetic; and visceral-autonomic (including cardiac atria, bladder, liver hilum and mesenteries).1 Tumours, or paragangliomas, may arise anywhere in this system. Paragangliomas have also been reported to have arisen in locations where paraganglia are not normally found, such as the duodenum,2 stomach,3 vulva,4 spinal cord,⁵ filum terminale⁶ and cauda equina.⁶ The majority of paragangliomas are nonfunctional and benign; however, they may secrete catecholamines or have malignant potential.1

CASE REPORT

A 52-year-old man complained of increasing low-back pain over 2 years. The pain began as an odd sensation described as a "deep itch" in the perianal area, accompanied by occasional sacral pain, which radiated down both legs to the knees. This tingling pain became constant, was increasing in intensity and had recently been interfering with his sleep. There was no history of low-back pain, no precipitating trauma and no aggravating or alleviating factors.

The patient appeared healthy and had a blood pressure of 130/70 mm Hg. Examination of the spine showed a normal range of motion. There was tenderness to palpation over the sacral region. Lower extremity examination indicated normal motor and sensory function. No changes in bowel, bladder or sexual function were reported.

Radiographs of the lumbar spine and sacrum showed a radiolucent area in the body of the sacrum. Bone scanning showed a large area of increased uptake in the sacrum with a central area of decreased uptake. Computed tomography (CT) in-

dicated a large, expanding, destructive mass involving the mid-sacrum (Fig. 1). CT-guided needle core biopsy gave a histologic diagnosis of paraganglioma.

Magnetic resonance imaging (MRI) demonstrated a $5 \times 5 \times 6$ -cm soft-tissue mass centred in the body of the sacrum at S3 (Fig. 2). The mass extended anteriorly and posteriorly through both cortices of the sacrum to involve the presacral fat anteriorly and the thoracolumbar fascia posteriorly. The mass was lobulated and well defined, and there was no evidence of invasion of pelvic structures, subcutaneous fat or

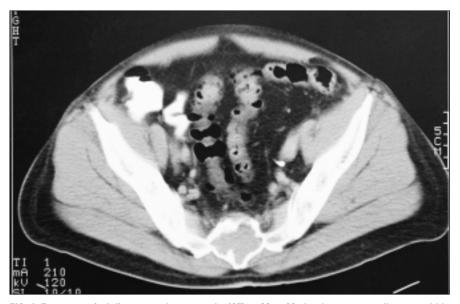

FIG. 1. Transverse (axial) computed tomography (CT) at S2 to S3 showing an expansile mass within the body of the sacrum.

From the *Division of Orthopaedic Surgery, †Division of Neurosurgery and ‡Division of Anatomical Pathology, Dalhousie University, Halifax, NS

Accepted for publication Oct. 7, 1998.

Correspondence to: Dr. Chad P. Coles, Division of Orthopaedic Surgery, Queen Elizabeth II Health Sciences Centre, Level 400, Halifax Infirmary Site, 1796 Summer St., Halifax NS B3H 3A7; colesc@is2.dal.ca

© 2000 Canadian Medical Association

skin. CT of the chest, abdomen and pelvis showed no evidence of other masses, consistent with a primary intraosseous sacral tumour. Results of routine laboratory investigations were all within normal limits.

Based on the histologic diagnosis, we decided to excise the tumour. Surgical resection was attempted through a posterior midline incision, exposing a vascular, red-dish-brown, pulsatile mass protruding posteriorly from a 2×3 -cm defect in the

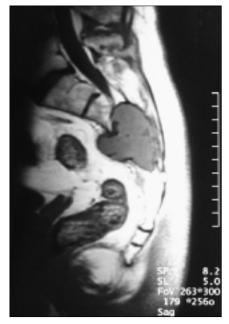

FIG. 2. Sagittal magnetic resonance T₁-weighted image revealing the sacral mass eroding through the anterior and posterior cortices of the sacral body.

sacrum. Because of the potential for significant blood loss, this attempt was aborted. A small specimen of the tumour revealed the same histologic pattern as the previous needle core biopsy specimen.

The patient was scheduled for further resection 6 weeks later. At angiography, performed 24 hours preoperatively, the middle sacral artery and right and left lateral sacral arteries were embolized by injection of large polyvinyl alcohol particles, rendering the tumour almost entirely avascular. At operation, the tumour appeared shrunken and no longer pulsatile. The defect in the posterior cortex of the sacral body was enlarged to expose the entire tumour. The S2 and S3 nerve roots were identified and spared. The tumour lifted off the anterior cortex of the sacrum relatively easily, revealing the defect in the anterior cortex where the tumour had extended anteriorly. The mass was removed. Small pockets of tumour remaining in the interface between tumour and sacrum were curetted and cauterized. The procedure was well tolerated, and there was no need for blood transfusion. Postoperative recovery was uncomplicated, and the patient was discharged home 5 days postoperatively.

The histologic characteristics of this tumour were typical of paragangliomas. The tumour was composed of tightly clustered nests of cells divided by delicate connective tissue septae ("Zellballen" pattern) and possessed a rich vascular network (Fig. 3). Tumour cells were large, epithelioid and contained round nuclei demonstrat-

ing some variation in size (Fig. 4). On immunohistochemical analysis , tumour cells were found to be positive for vimentin, neuron specific enolase and chromogranin. Scattered S-100 positive cells were identified.

Follow-up at 2 years showed complete resolution of preoperative symptoms, and magnetic resonance imaging revealed no evidence of local recurrence. In addition, Indium-111-octreotide scintigraphy⁷ performed 1 year after resection, also showed no evidence of local recurrence and no other primary or secondary paragangliomas.

DISCUSSION

Paragangliomas are neoplasms derived from neurosecretory cells believed to be of neural crest origin. These lesions are relatively uncommon and tend to occur in a variety of locations normally rich in paraganglionic tissue, including arteries, vagal system, sympathetic chain and certain viscera. The cellular architecture of these neoplasms is similar to that of normal paraganglionic tissues, with the predominant cell being the type I, or chief cell, arranged in compact nests ("Zellballen" pattern). Interspersed type II, or sustentacular cells, which are S-100 positive⁸ are also present within these neoplasms.

A MEDLINE search of articles published between 1966 and 1997 (key words "paraganglioma" or "neuroendocrine tumour") was conducted. Paragangliomas associated with the spine are unusual, with fewer than 150 cases previously reported



FIG. 3. Tightly clustered nests of tumour cells divided by delicate connective tissue septae ("Zellballen" pattern) (hematoxylin–eosin stain; original magnification \times 40).

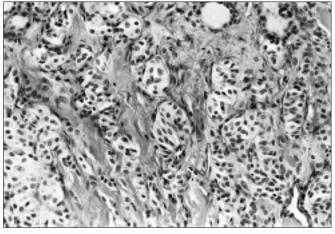

FIG. 4. Large, epithelioid tumour cells containing round nuclei demonstrating some variation in size (hematoxylin–eosin stain; original magnification \times 160).

in the literature. Most of these have been intradural, extramedullary lesions in the lumbar region. Cases have been reported as cephalad as T5, with others extending as far caudad as S1.9 Only 2 studies have reported extradural extension from an intradural lesion. Vertebral erosion as a result of compression by adjacent tumour has been reported; however, to our knowledge, no case of a paraganglioma originating primarily within bone has been published.

This is the first report of an intraosseous paraganglioma, centred within the sacral body. The anterior and posterior cortices of the sacral body were eroded with extraosseous extension of the tumour. This lesion was clearly extradural, and although it encroached upon the S2 and S3 nerve roots posteriorly, it did not appear to arise from the sacral nerve roots or the filum terminale. The histologic features were characteristic of a paraganglioma. CT of the chest and abdomen, as well as 111 Inoctreotide scintigraphy showed no evidence of metastases or other primary lesion. Two years postoperatively, there was no evidence of local recurrence on MRI.

The reported occurrence of paragangliomas outside the usual distribution of paraganglionic tissue may be a reflection of the migratory and differentiation properties of neural crest cells during embryogenesis. Abnormalities in these processes may produce ectopic nests of cells capable of neoplastic transformation.

The differential diagnosis of a lytic lesion of the sacrum must include chordoma, ¹¹ aneurysmal bone cyst, ¹² and giant cell tumour, ¹³ as well as osteoblastoma, ¹⁴ chondrosarcoma, ¹⁵ hemangiopericytoma, ¹⁶ lymphoma, ¹⁷ multiple myeloma, ¹⁷ or metastatic disease. Tumours such as carcinoids, ⁸ plasmacytoma, ¹⁸ chondroblastoma, ¹⁹ mesenchymal chondrosarcoma, ²⁰ myxopapillary ependymoma, ²¹ and giant sacral schwannoma, ²² have rarely been reported in the sacrum and should also be considered. Although rare, paraganglioma should now be considered in the differential diagnosis of a destructive lesion of the sacrum.

References

- Glenner GG, Grimley PM. Tumors of the extra-adrenal paraganglion system (including chemoreceptors). In: Atlas of tumor pathology, ser 2, fasc 9. Washington: Armed Forces Institute of Technology; 1974. p. 1-90.
- Scheithauer BW, Nora FE, LeChago J, Wick MR, Crawford BG, Weiland LH, et al. Duodenal gangliocytic paraganglioma: clinicopathologic and immunocytochemical study of 11 cases. *Am J Clin Pathol* 1986; 86:559-65.
- Schimid C, Beham A, Steindorfer P, Aubock L. Non-functional paraganglioma of the stomach. Virchows Arch A Pathol Anat Histopathol 1990;417:261-6.
- Colgan TJ, Dardick I, O'Connell G. Paraganglioma of the vulva. Int J Gynecol Pathol 1991;10:203-8.
- Silverstein AM, Quint DJ, McKeever PE. Intradural paraganglioma of the thoracic spine. Am J Neuroradiol 1990;11:614-6.
- Sonneland PR, Scheithauer BW, LeChago J, Crawford BG, Onofrio BM. Paraganglioma of the cauda equina region. Clinicopathologic study of 31 cases with special reference to immunocytology and ultrastructure. Cancer 1986;58:1720-35.
- Kwekkeboom DJ, van Urk H, Pauw BK, Lamberts SW, Kooij PP, Hoogma RP, et al. Octreotide scintigraphy for the detection of paragangliomas. J Nucl Med 1993;34:873-8.
- Schnee CL, Jurst RW, Curtis MT, Friedman ED. Carcinoid tumor of the sacrum: case report. Neurosurgery 1994;35:1163-7.
- Kamalian N, Abbassioun K, Amirjamshidi A, Shams-Shahrabadi M. Paraganglioma of the filum terminale. Report of a case and review of the literature. *J Neurol* 1987;235:56-9.
- Iliya AR, Davis RP, Seidman RJ. Paraganglioma of the cauda equina: case report with magnetic resonance imaging description. Surg Neurol 1991;35:366-7.

- Bethke KP, Neifeld JP, Lawrence W Jr. Diagnosis and management of sacrococcygeal chordoma. *J Surg Oncol* 1991;48:232-8.
- Capanna T, Van Horn JR, Biagini R, Ruggieri P. Aneurysmal bone cyst of the sacrum. Skeletal Radiol 1989:18:109-13.
- Turcotte RE, Sim FH, Unni KK. Giant cell tumor of the sacrum. *Clin Orthop* 1993; 291:215-21.
- Lucas DR, Unni KK, McLeod RA, O'Connor MI, Sim FH. Osteoblastoma: clinicopathologic study of 306 cases. *Hum Pathol* 1994;25:117-34.
- 15. O'Connor MI, Sim FH. Salvage of the limb in the treatment of malignant pelvic tumors. *J Bone Joint Surg [Am]* 1989;71:481-94.
- Wold LE, Unni KK, Cooper KL, Sim FH, Dahlin DC. Hemangiopericytoma of bone. Am J Surg Pathol 1982;6:53-8.
- Myllyla V, Jalovaara P, Paivansalo M, Kallioinen M, Tuominen H. Primary malignant sacrococcygeal tumours: reasons for diagnostic delay. *Bildgebung* 1990;57:79-84.
- Ampil FL, Mills GM, Burton GV, Abreo F. Solitary plasmacytoma of the sacrum presenting as a pelvic mass: report of two cases. South Med J 1995;88:494-6.
- Akai M, Tateishi A, Machinami R, Iwano K, Asao T. Chondroblastoma of the sacrum. A case report. Acta Orthop Scand 1986;57:378-81.
- Nguyen BD, Daffner RH, Dash N, Rothfus WE, Nathan G, Toca AR Jr. Case report 790. Mesenchymal chondrosarcoma of the sacrum. *Skeletal Radiol* 1993;22:362-6.
- Moellenken SM, Seeger LL, Eckardt JJ, Barzdorf U. Myxopapillary ependymoma with extensive sacral destruction: CT and MR findings. J Comput Assist Tomogr 1992; 16:164-6.
- Santi MD, Mitsunaga MM, Lockett JL. Total sacrectomy for a giant sacral schwannoma. A case report. *Clin Orthop* 1993; 294:285-9.